

ISUOG Basic TrainingAssessing the Neck & Chest



Learning objectives

At the end of the lecture you will be able to:

- Recognise the differences between the normal & most common abnormal ultrasound appearances of the neck (plane 6)
- Recognise the differences between the normal & most common abnormal ultrasound appearances of the chest (planes 7-10), excluding the heart



Key questions

- What are the key ultrasound features that describe the normal appearance of the fetal neck?
- What probe movements should be used to distinguish between true & a false positive suspicion of nuchal abnormality?
- What are the key ultrasound features that distinguish between normal & abnormal appearances of the fetal lungs?
- Which abnormalities should be excluded after correct assessment of the neck & chest, excluding the heart?



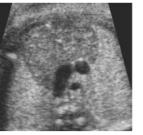

Neck & Chest

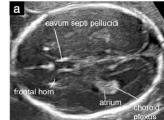

Anatomical area	Plane	Description
Head	6	transcerebellar plane*
Thorax	7 10	lungs, (4 chamber view of heart)3 vessel trachea (3VT) view of heart

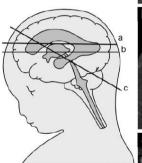

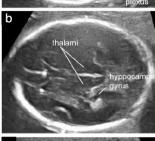

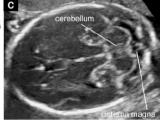

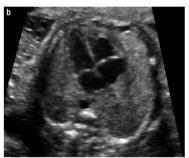

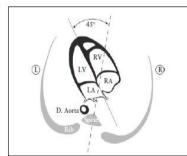

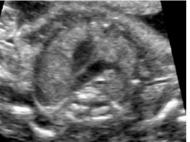



* measurement required



20 + 2 planes & abnormal appearances

Plane	Area	Abnormal appearances (50+IUD) excluded by the correct 2+20 approach
Sweep 1		Anencephaly, IUD
1-3	Spine	Abnormal abdominal situs, left sided diaphragmatic hernia, meningocoele, Open spina bifida, sacral agenesis, sacral coccygeal teratoma,
4-6	Head	Alobar holoprosencephaly, banana shaped cerebellum, cystic hygroma, large posterior fossa cyst, lemon shaped skull, occipital encephalocele, skin edema, ventriculomegaly, lymphangioma
7-10	Thorax	AVSD, CPAM, double aortic arch, ectopia cordis, overriding aorta, persistent left vena cava*, right aortic arch, severe aortic stenosis, coarctation & pulmonary stenosis, significant pericardial effusion (>4.0mm) & pleural effusion (>4.0mm), hydrothorax, situs inversus/ambiguous, tetralogy of fallot, transposition, univentricular heart, CCAM, sequestration CDH,
11-13	Abdom en	Ascites, bilateral renal agenesis, duodenal atresia, echogenic bowel*, gastroschisis, omphalocoele, renal pelvic dilatation (>7.0mm AP), small/absent stomach
14	Pelvis	Cystic renal dysplasia, lower urinary tract obstruction, 2 vessel cord
15-17	Limbs	Fixed flexion deformities wrist, severe skeletal dysplasia (some), talipes
18-20	Face	Anopthalmia, cataract*, cleft lip, proboscis*, severe micrognathia

AVSD – atrioventricular septal defect CPAM – congenital pulmonary airway malformation IUD - intrauterine death * optional, for local decision as to whether or not included



Moving through the 20 planes

Plane	Description
1 2 3	Sagittal complete spine with skin covering Coronal complete spine Coronal section of body
4 5 6	Transventricular plane* Transthalamic plane* Transcerebellar plane*
7 8 9	Lungs, 4 chamber view of heart Left ventricular outflow tract (LVOT) Right ventricular outflow tract (RVOT) & crossover of LVOT 3 vessel trachea (3VT) view of heart



planes 4, 5 & 6 From plane 4 to 5 – (rotate &) slide minimally From plane 4 to 6 - rotate

^{*} measurement required

Plane 6

- Focale zone at appropriate level
- Image at appropriate depth
- Angled axial plane of the head
- Symmetric appearance of cerebellar
- Midline falx imaged
- Thalami imaged
- CSP imaged
- Cerebellar vermis and 4th ventricle imaged
- Cisterna magna imaged

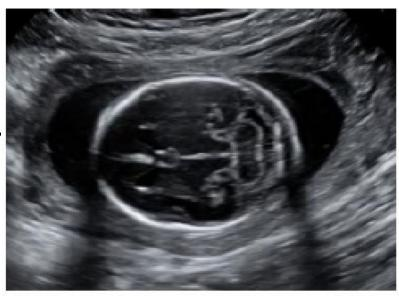



Moving through the 20 planes

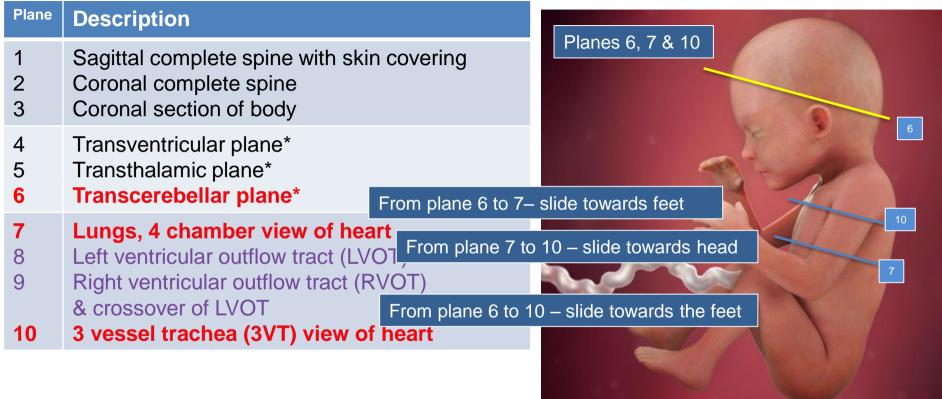

What are the key ultrasound features that describe the normal appearance of the fetal neck?

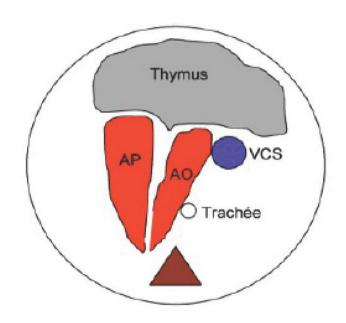

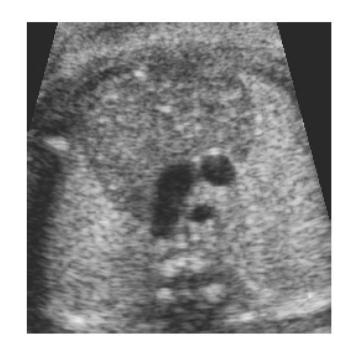



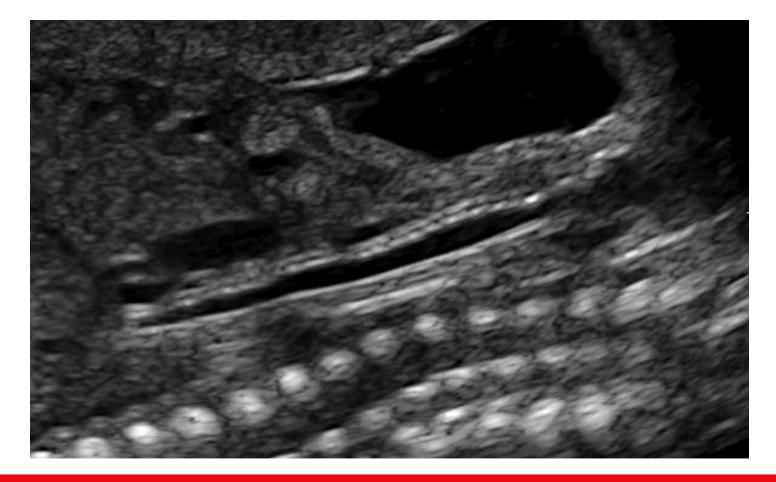



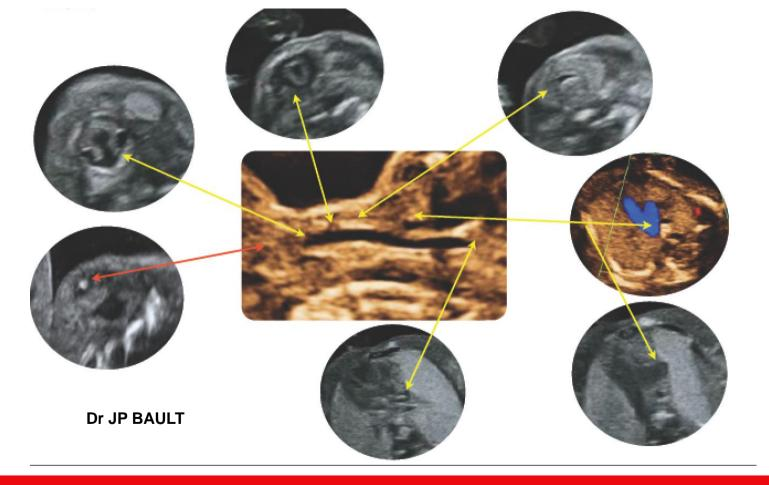



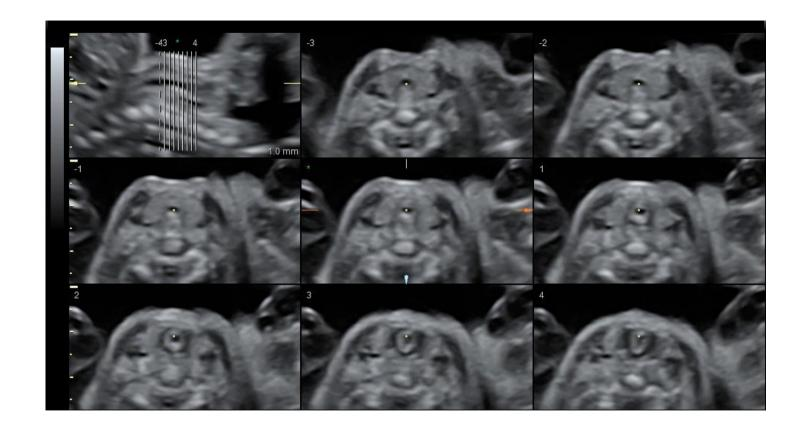



What are the key ultrasound features that describe the normal appearance of the fetal chest?

- Contents:
 - Lung
 - Mediastinum :
 - Heart
 - Thymus
 - Internal structures : trachea, esophagus
 - Arteries & veins : aorta, SCV, IVC, PA
 - Bones
 - Xiphoid process and diaphragm



Plane 7

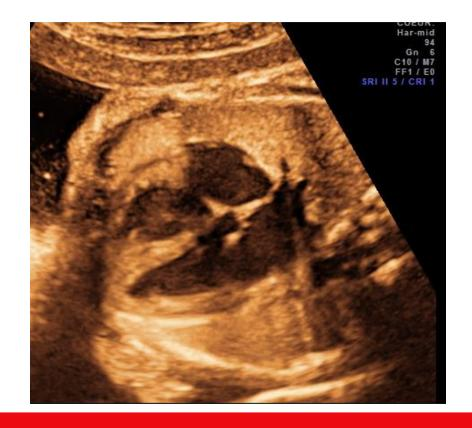



Probe movements

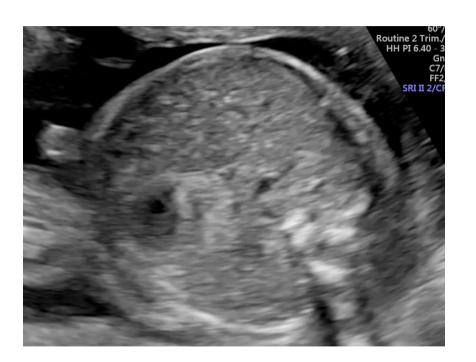

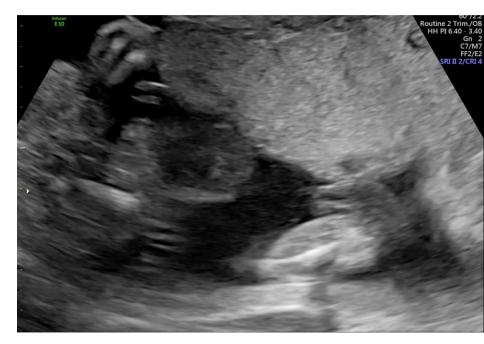



Parasagittal plane

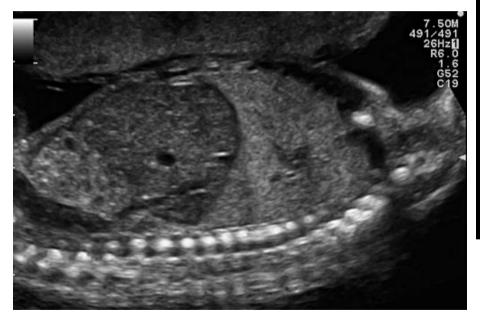

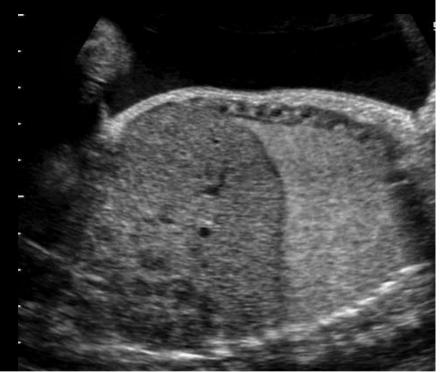



What probe movements should be used to distinguish between true & a false positive suspicion of nuchal abnormality?

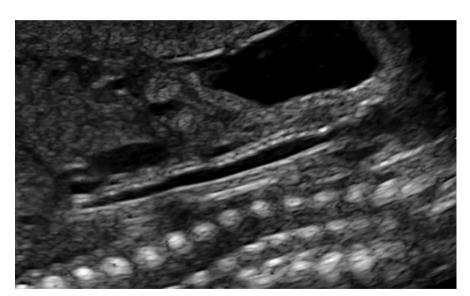

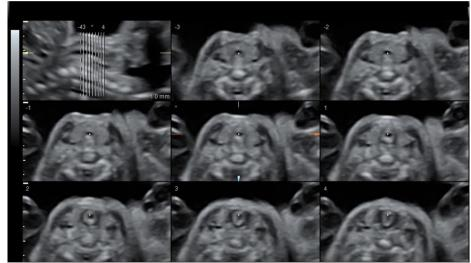



Which abnormalities should be excluded after correct assessment of the neck?

- Nuchal edema
- Encephalocele
- Lymphangioma
- Thyroid problems
- Hypoplastic Thymus

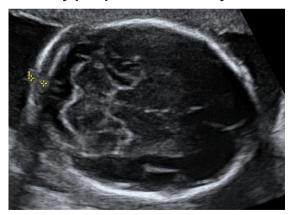

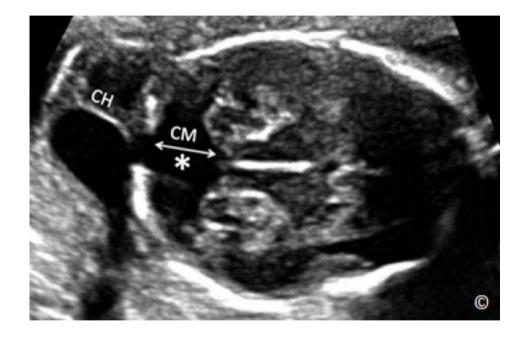



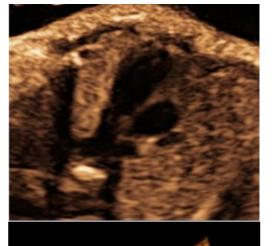

Thymic hypoplasia- aplasia

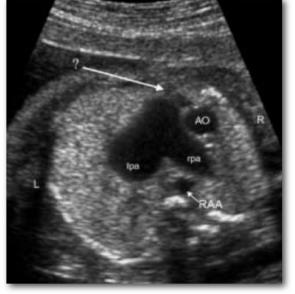

Dr JM Levaillant

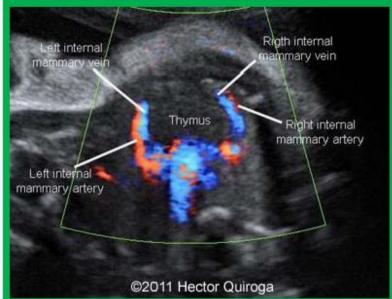

Normal thymus

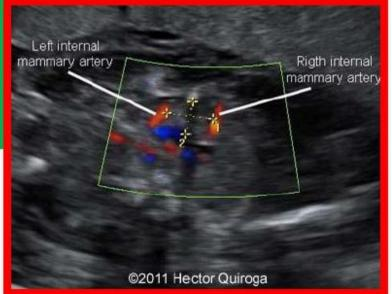

Hypoplasic thymus



Thyroid

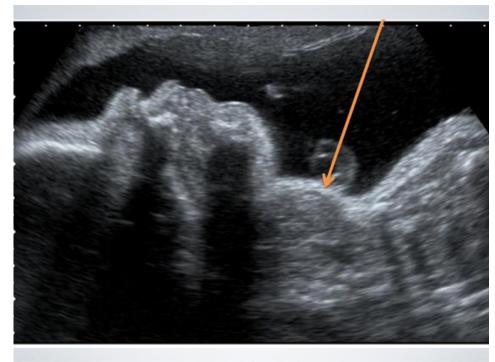

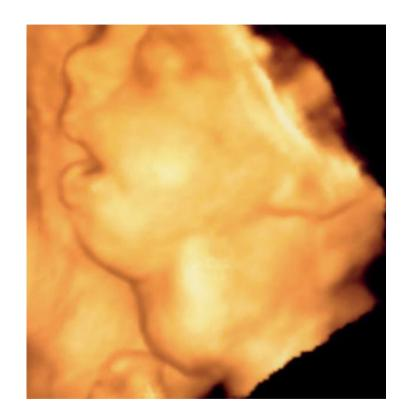

Dr JM Levaillant



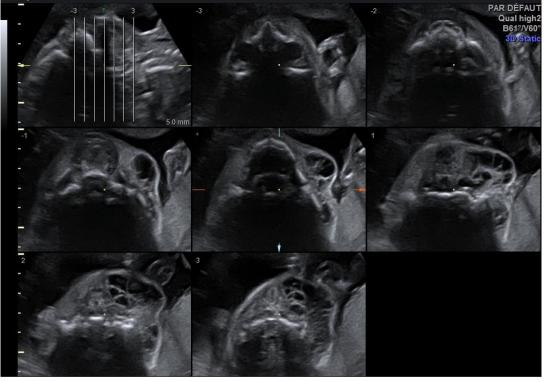

Lymphangioma

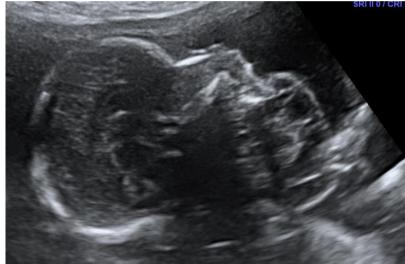



What are the key ultrasound features that distinguish between normal & abnormal appearances of the fetal lungs?

- Types of anomalies:
 - Abnormal hyperechogenicity of pulmonary tissue (CCAM, sequestration,...)
 - Anechogenous:
 - Free-fluid:
 - Pleural effusion
 - Hydrothorax
 - Cystic lesions:
 - Pulmonary origin (CCAM, bronchogenic cyst,...)
 - Extra-thoracic origin (CDH)
 - Association of cystic and echogenicity anomalies (CDH, CCAM)



What are the key ultrasound features that distinguish between normal & abnormal appearances of the fetal lungs?

- Types of anomalies:
 - Abnormal echogenicity of pulmonary tissue:
 - Hyperechogenicity:
 - Diffuse
 - Localized
 - Anechogenous images:
 - Cysts
 - Presence of extra-thoracic structures (stomach...)
 - Pleural effusion



Which abnormalities should be excluded after correct assessment of the chest, excluding the

- Lung Malformations: heart?
 - Congenital Cystic Adenomatoid Malformation (CCAM)
 - Broncho-pulmonary Sequestration (BPS) (& Arteriovenous malformation)
 - Bronchogenic Cyst, Bronchiol stenosis, Congenital lobar emphysema...
- Unilateral Pulmonary Hypoplasia or Aplasia
- Congenital diaphragmatic hernia
- Hydrothorax (pleural effusion)



Abnormal echogenicity of pulmonary tissue : CCAM

- Most commonly diagnosed lung Malformation in prenatal
- Abnormal branching of immature bronchioles
- Both cystic and solid areas
 - Type I: Single or multiple cyst (3-10 cm diam.) surrounded by smaller cysts and a compresse normal parenchyma
 - Type II: Various smaller cyst (0,5-2cm)lined cuboidalor culmunar epithelial cells
 - Type III: Small cystic lesions rarely larger then 0,2 cm.



Abnormal echogenicity of pulmonary tissue (diffuse and localized):CCAM

- Transcription in Ultrasound Finding:
 - Type I: Single or multiple large anechoic cysts with usually mediastinal shift
 - Type II: Variable appearances depending on the composition of the malformation
 - Type III: homogeneously solid masses with normal adjencent parenchyma

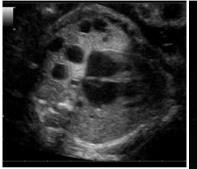

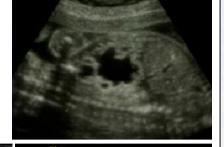

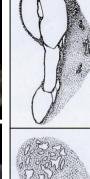

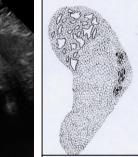

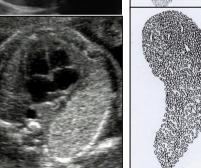



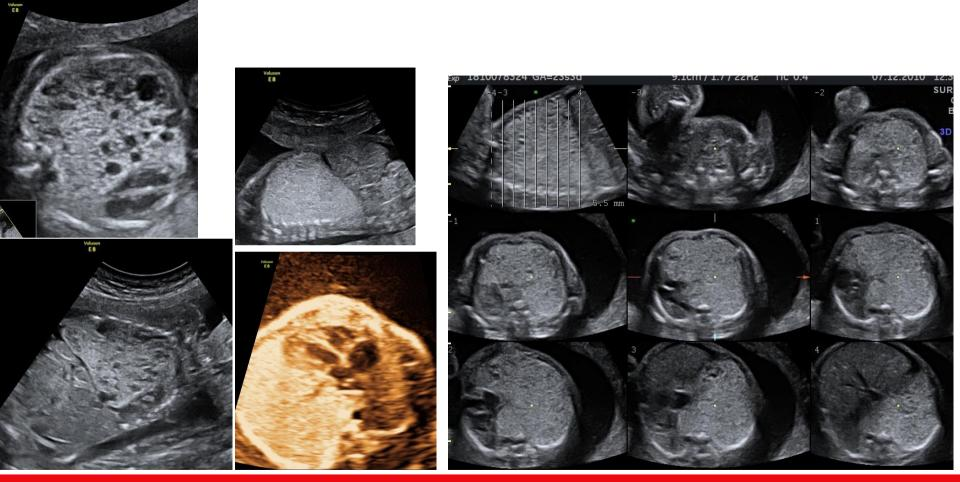



Abnormal echogenicity of pulmonary tissue (diffuse and localized): Right CDH

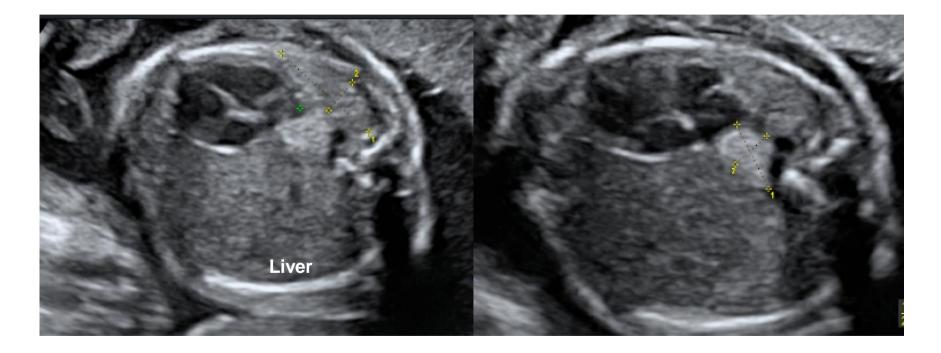



Abnormal echogenicity of pulmonary tissue Bronchopulmonary sequestration

- Embryonic mass composed of non-functioning primitive lung tissue that does not communicate with the tracheobronchial tree and has anomalous systemic blood supply (supply by a systemic artery and drained by a pulmonary or a systemic vein)
- Extralobar (25%) or intralobar(75%)
- Usually on the base of lungs



Bronchopulmonary sequestration

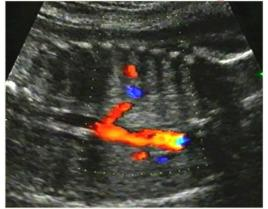

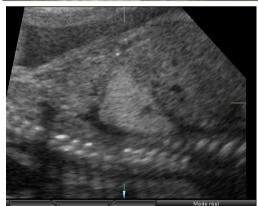

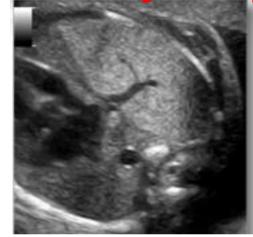

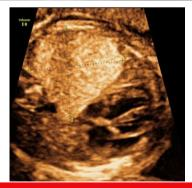

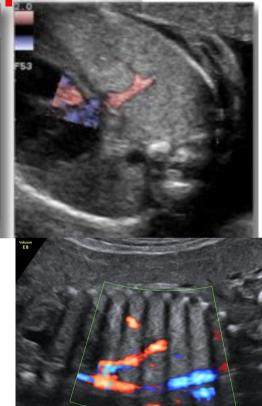



Pleural effusion: minimal to hydrothorax

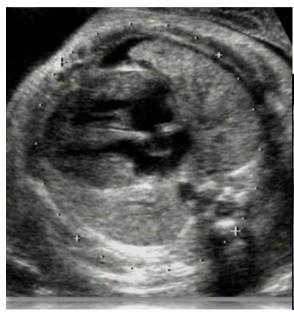

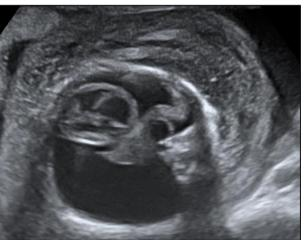

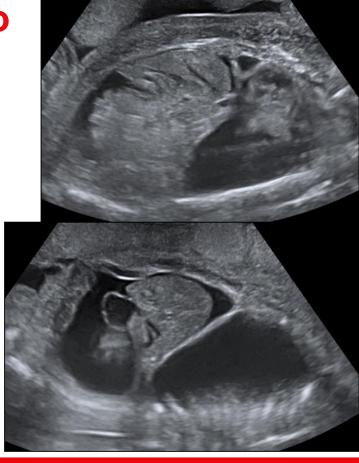



Association of cystic and echogenicity anomalies CDH: left CDH

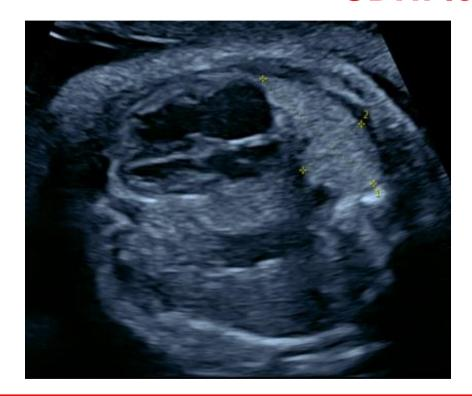

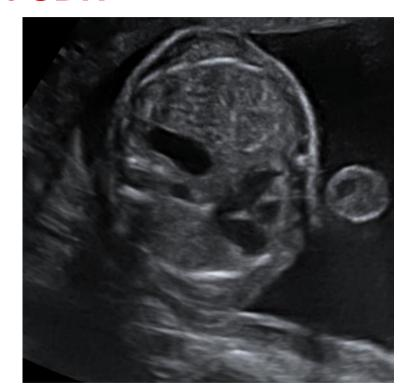



Echogenicity anomalies: CDH

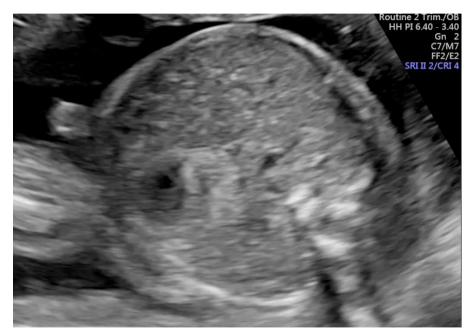

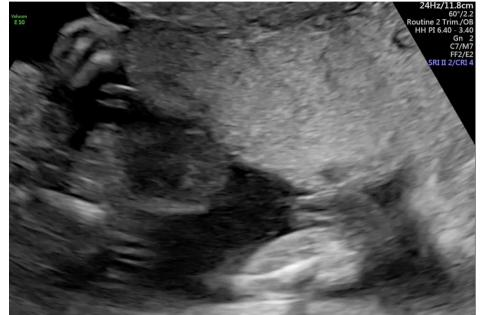



Key points

- 1. Sliding between planes 6,7 and 10 allows identification of the most common pathologies of the neck and the chest
- 2. Always double check the structures with a sagittal and parasagittal sweep
- 3. Verify echogenicity and homogeneity of the lungs
- 4. Your role is to distinguish between the range of normal & abnormal appearances
- 5. Any appearance which you cannot confirm as normal should be referred for a more experienced opinion





ISUOG Basic Training by <u>ISUOG</u> is licensed under a <u>Creative Commons Attribution-NonCommercial-NoDerivatives 4.0 International License</u>.

Based on a work at https://www.isuog.org/education/basic-training.html.

Permissions beyond the scope of this license may be available at https://www.isuog.org/

