

ISUOG Basic Training Cervical Assessment



Learning objectives

At the end of this lecture you should be able to:

- Visualise & measure the cervix in pregnant patients with vaginal sonography
- Identify & manage pregnant patients with short cervix
- Manage patients with threatened preterm labour



Key questions

- What is the correct technique for assessing cervical length (CL) using transvaginal imaging?
- When in pregnancy are cervical length measurements useful?

Cervix can be visualised transabdominally but poorly

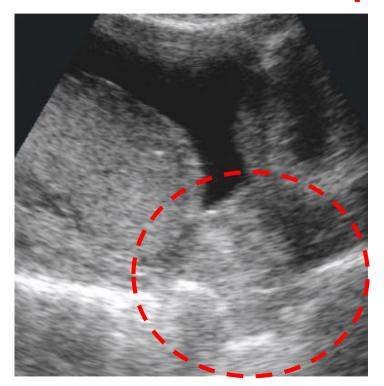

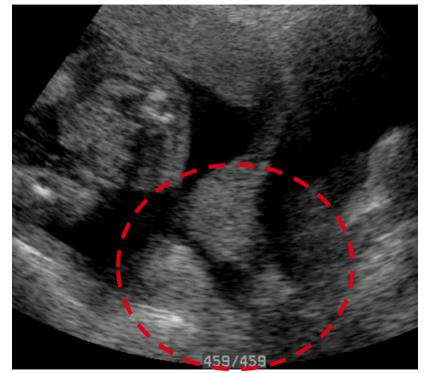



Vaginal sonography of the cervix

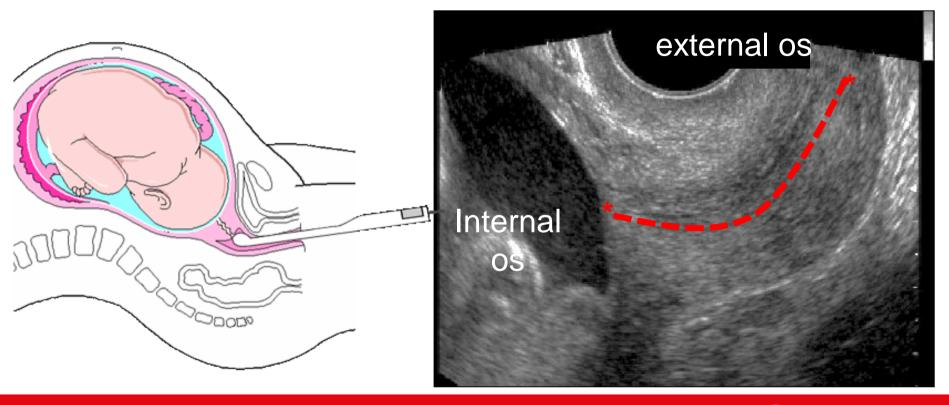

Normal cervix & short cervix

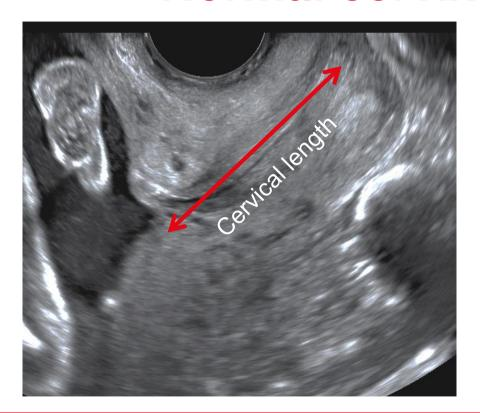

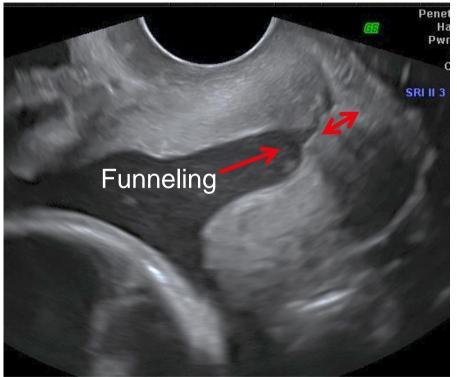



Full bladder & cervical length

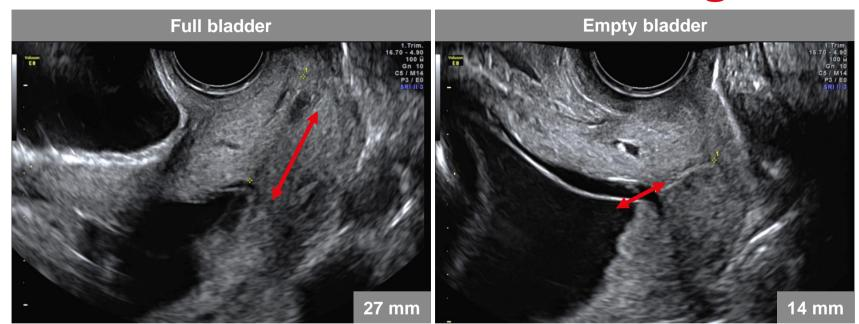

Full Bladder:

- Can artificially increase the cervical length
- Can obscure the presence of cervical funneling



Normal cervical length

6614 pregnancy Cx measurements between 16 – 36 weeks

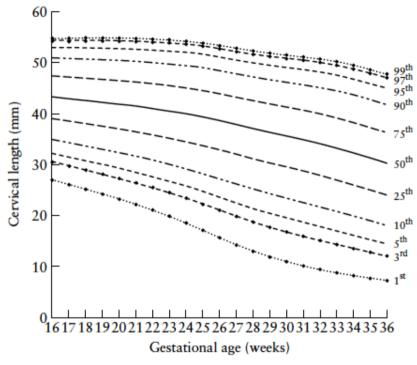

Salomon et al, UOG 2009, 33: 459

Risk of premature delivery

23 week CL in 2567 singleton pregnancies

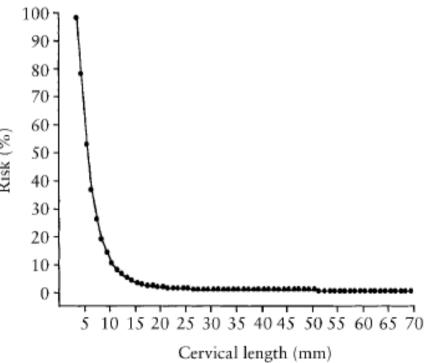

Heath et al, UOG, 1998,12:312



Protocol for cervical assessment

- Patient in gynecological position, empty bladder
- Vaginal probe > 5 MHz in a lubricated disposable sheath
- Gently place the probe in the anterior vaginal fornix and ensure a sagittal view of the cervix is obtained
- Large image (> 75% of screen)
- Identify the internal os, external os, cervical canal & endocervical mucosa. Beware segmental contractions of the lower uterus
- Avoid excessive pressure with the probe because it may cause inaccurate estimation of cervical length
- Take time, at least three measurements and use the shortest



Segmental thickening of the lower uterus: be careful not to overestimate the cervical length

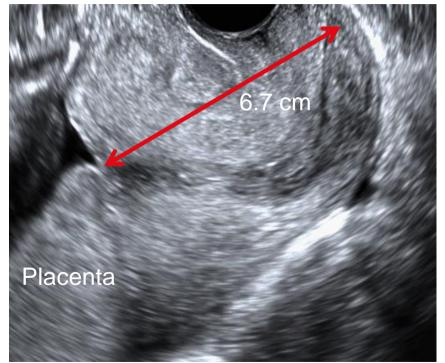

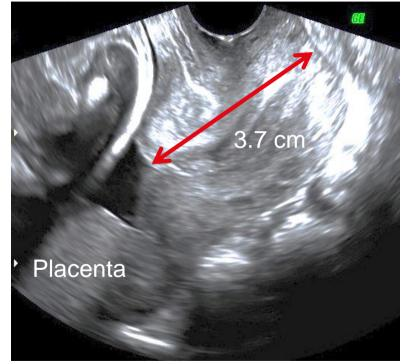



Visualising the cervical mucosa

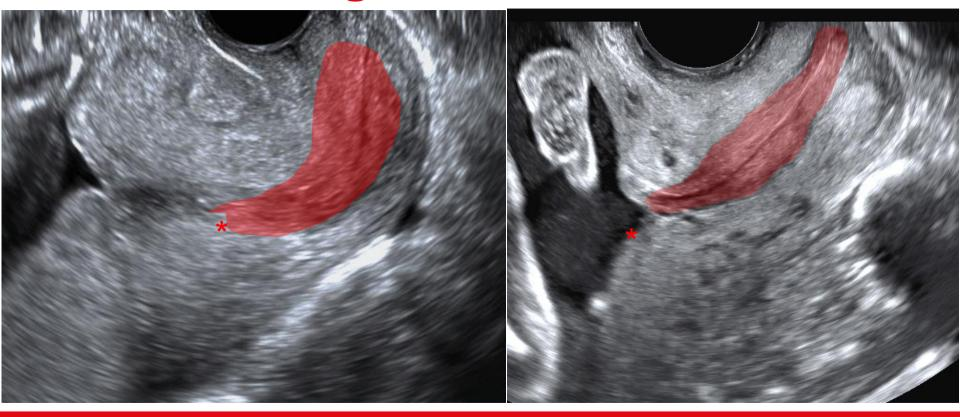



Segmental contractions of the lower uterus

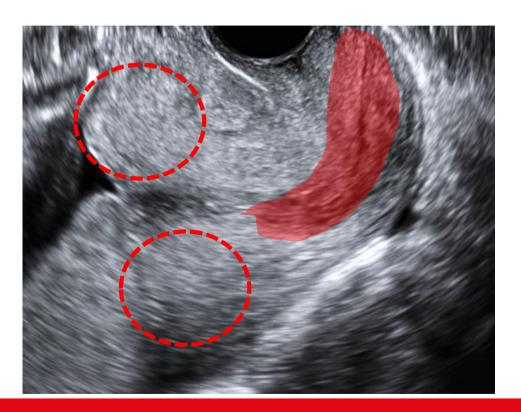





Patient rushed in at night for an emergency cerclage

Outpatient scan: ? funneling

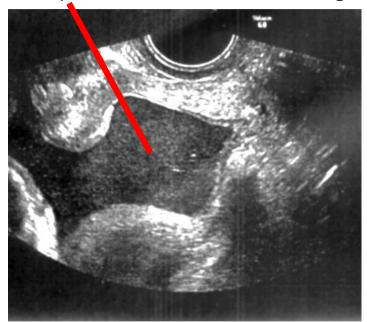

Upon admission

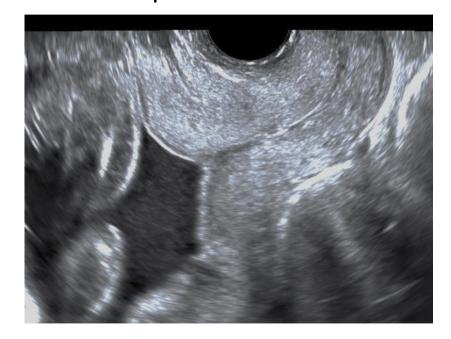

Cervix is soft, avoid undue pressure

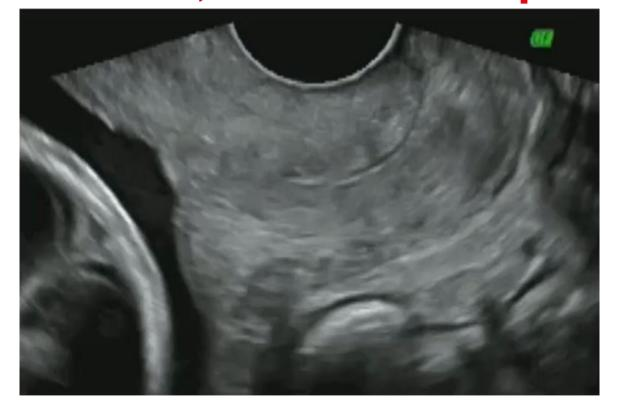



The proper technique to visualise and measure the cervix with vaginal sonography

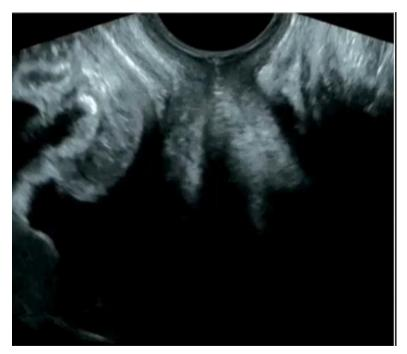

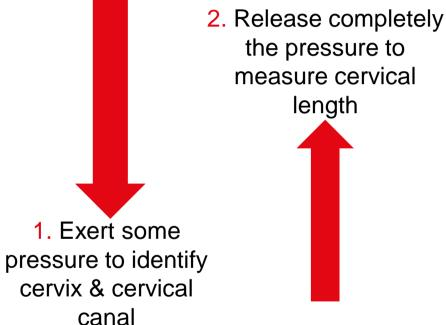

Cervical length & preterm delivery in asymptomatic patients The Fetal Medicine F

Ultrasound Obstet Gynecol 2008; **31**: 549–554
Published online in Wiley InterScience (www.interscience.wiley.com). **DOI**: 10.1002/uog.5333

Cervical length and obstetric history predict spontaneous preterm birth: development and validation of a model to provide individualized risk assessment

E. CELIK*, M. TO*, K. GAJEWSKA*, G. C. S. SMITH† and K. H. NICOLAIDES* on behalf of The Fetal Medicine Foundation Second Trimester Screening Group

Screening by a combination of obstetric history and cervical length provides a higher detection rate than either method alone. For a screen-positive rate of 10%, the respective detection rates are about 80% and 60% in identifying extreme and early preterm birth.



Vaginal progesterone in women with an asymptomatic sonographic short cervix in the midtrimester

- 775 women
- Significant reduction in the risk of preterm birth 33 weeks of gestation
- 12.4% vs 22.0%; RR, 0.58;
 95% CI, 0.42– 0.80
- Number needed to treat 11

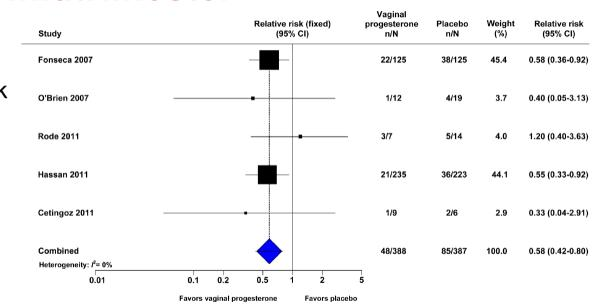

Romero R et al, AJOG 2012, 206:124.e1-19



Cervical length & threatened preterm labour

Delivery < 7 days and CL

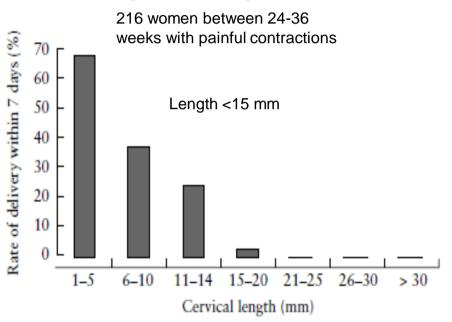

Randomised control trial (RCT) of CL (cutoff 15 mm, n = 41)

	CL	Controls
Delivery ≤ 34 weeks	9.5 %	15 %
Unnecessary steroids	14 %	90 %
Tocolysis	33.3%	100%
Delivery < 35 weeks without steroids	0	0

Tsoi et al, UOG, 2003, 21:552

Alfirevic et al, UOG 2007, 29:47



Short term prediction of preterm birth

Variable	Probability of delivery < 7days			
	Pre-test	Positive test	Negative test	
Positive fibronectin	20 %	48%	7 %	
No fetal breathing	20%	89%	8 %	
Short cervix on ultrasound	20%	63 %	7 %	

Boots et al, AJOG 2014, 210:54.e1-10



Contingent use of fetal fibronectin & CL in preterm labour

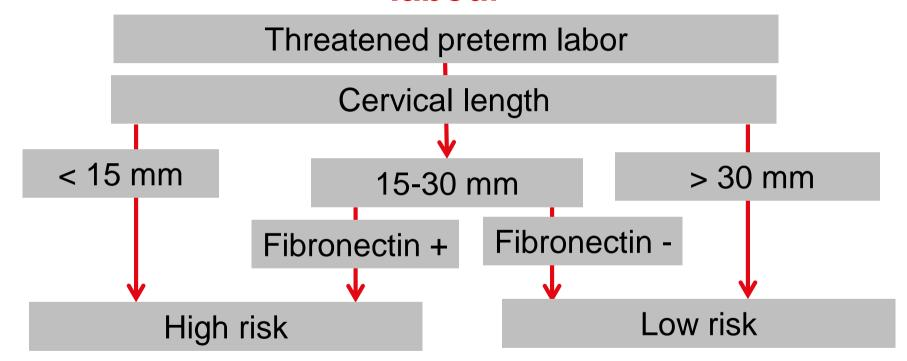

Audibert, J Obstet Gynaecol Can. 2010, 32:307-12



Key points

- The transvaginal approach should be used in preference to the transabdominal approach when examining the cervix with ultrasound
- The correct technique should always be used
- Care should be taken not to overestimate the cervical length
- Excessive pressure with the probe should be avoided when measuring the cervical length





ISUOG Basic Training by <u>ISUOG</u> is licensed under a <u>Creative Commons Attribution-NonCommercial-NoDerivatives 4.0 International License</u>.

Based on a work at https://www.isuog.org/education/basic-training.html.

Permissions beyond the scope of this license may be available at https://www.isuog.org/

