# ISUOG Education 2020



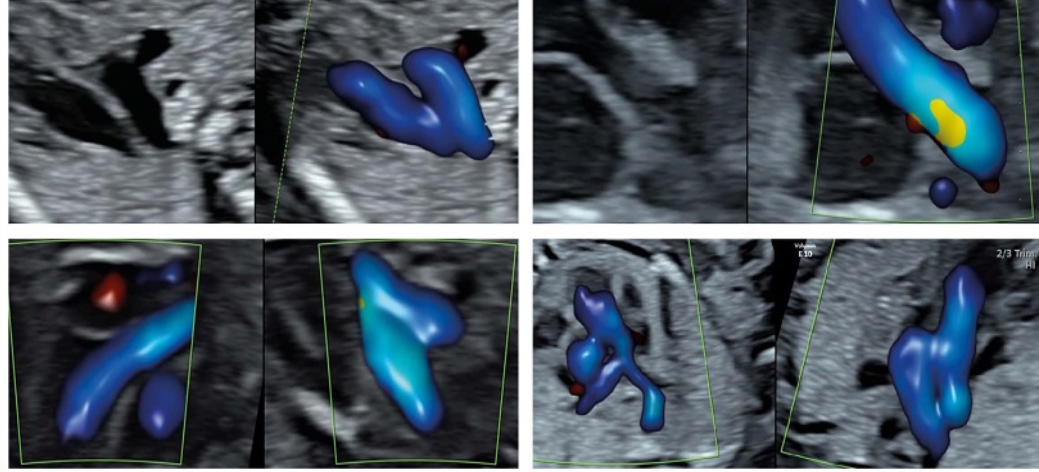

## Cardiac advanced online series

**Course chair:** Dr. Simon Meagher (Australia)

**Faculty:** Prof. Dario Paladini (Italy), Prof. Julene Carvalho (UK)

**09:00 GMT • 10:00 CEST • 18:00 AEST**

Register for all 3 courses to attend, watch and learn from the best.

**Register now ▶**



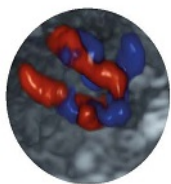

### Malformation of the Fetal Semilunar Valves

**12 September 2020**




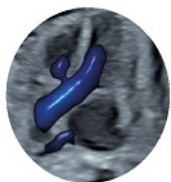

### Override Anomalies (Conotruncal part 1)

**14 November 2020**



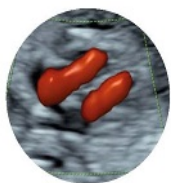

### Transposition of the great arteries (Conotruncal part 2)

**12 December 2020**



**Our previous delegates said:**

*"Very relevant to clinical practice"*

*"Great course, especially the fact that it was live streamed"*

Type	Fees	
	ISUOG Member	ISUOG Non-member
General	£150	£205*
Sonographer & Trainee	£100	£115*
Middle income countries	£50	£65*
Low resource countries	£25	£40*



\*Fees for non-members include ISUOG basic membership for one year, starting from the time of the course.

Visit our website to register and find out more  
[education@isuog.org](mailto:education@isuog.org) | +44 (0)20 7471 9955



## ISUOG Consensus Statement on rationalization of gynecological ultrasound services in context of SARS-CoV-2

### INTRODUCTION

Given the challenges of the current coronavirus (SARS-CoV-2) pandemic and to protect both patients and ultrasound providers (physicians, sonographers, allied professionals), the International Society of Ultrasound in Obstetrics and Gynecology (ISUOG) has compiled the following expert-opinion-based guidance for the rationalization of ultrasound investigations for gynecological indications.

While the provision of ultrasound is an essential service and all individuals with gynecological complaints deserve high-quality investigation, the current coronavirus disease 2019 (COVID-19) pandemic warrants triaging of referrals for gynecological ultrasound assessment. This is based on the following principles related to a pandemic:

1. Medical resources should be spared and prioritized.
2. Maximum care should be taken to avoid unnecessary contact between (potentially infected) medical personnel and (potentially infected) patients. The risk of transmission is particularly high during ultrasound investigations as neither the medical personnel nor the patient can abide by the social distancing recommendations.
3. Visits should be limited to those strictly necessary, to avoid spread of the virus.

Therefore, ultrasound appointments for gynecological indications should be triaged based on the clinical scenario, as follows:

1. Ultrasound assessments that should be performed without delay (**NOW**);
2. Ultrasound assessments that can be delayed for a few weeks (**SOON**);
3. Ultrasound assessments that can be delayed for the duration of the pandemic (**LATER**).

This guideline focuses on patients with gynecological complaints. Recommendations for each triage category are summarized in Table 1 and justification is provided within the document.

### PRIORITIZATION OF SCANS BASED ON CLINICAL SCENARIO

#### Acute pelvic pain (NOW)

Acute and non-resolving pelvic pain should continue to be considered a gynecological emergency until proven otherwise. When pregnancy has been ruled out based on a negative urinary pregnancy test, the following scenarios should be considered as a possible etiology:

- Ovarian torsion: in the majority of cases (other than transient states of ovarian torsion), emergency surgical intervention is warranted. Though ovarian torsion remains a clinical diagnosis, ultrasound is critical in the evaluation of patients with acute pelvic pain.
- Ruptured hemorrhagic ovarian cyst: while this is often very painful, outpatient medical management with analgesia is generally sufficient. Ultrasound assessment is necessary to rule out ovarian torsion.
- Pelvic inflammatory disease (PID) and/or tubo-ovarian abscess (TOA): symptoms may overlap with those related to SARS-CoV-2 infection (e.g. fever). As with ovarian torsion, diagnosis and treatment can be guided by ultrasound findings when TOA is present. Ruling out TOA is a critical component of the management of patients with PID.

#### Non-acute pelvic pain (LATER)

For the purposes of this guideline, we have grouped together all forms of non-acute pelvic pain, including the following:

- Chronic pelvic pain;
- Cyclical dyschezia;
- Dysmenorrhea;
- Dyspareunia.

Endometriosis and adenomyosis are amongst the most common conditions leading to any of these pain complaints. In many cases, a number of symptoms are present. While these are extremely troublesome

**Table 1** Recommended rationalization of ultrasound scans for gynecological indications in context of COVID-19 pandemic

Priority	Action/allocation	Clinical scenario
NOW	Patient should present without delay to emergency department for immediate investigation	<ul style="list-style-type: none"> <li>● Acute persistent pelvic pain               <ul style="list-style-type: none"> <li>- Ovarian torsion</li> <li>- Ruptured hemorrhagic ovarian cyst</li> <li>- Pelvic inflammatory disease and/or tubo-ovarian abscess</li> </ul> </li> <li>● Postoperative/procedure complications</li> <li>● Ovarian hyperstimulation syndrome</li> <li>● Abdominopelvic 'mass' with symptoms (e.g. distension secondary to ascites)</li> <li>● Abnormal uterine bleeding               <ul style="list-style-type: none"> <li>- Menorrhagia with severe anemia or hemodynamic instability</li> </ul> </li> </ul>
SOON	Ultrasound can be delayed for 2–4 weeks	<ul style="list-style-type: none"> <li>● Abnormal uterine bleeding               <ul style="list-style-type: none"> <li>- Postmenopausal bleeding</li> <li>- Postcoital bleeding</li> </ul> </li> <li>● Abdominopelvic 'mass'               <ul style="list-style-type: none"> <li>- High risk of malignancy as per IOTA-ADNEX model (<math>\geq 10\%</math>)</li> </ul> </li> <li>● Ultrasound staging for biopsy-proven or incidentally diagnosed (during unrelated imaging) gynecological malignancy, if useful for management</li> <li>● Signs of recurrent gynecological malignancy</li> <li>● Family history of gynecological malignancy with genetic predisposition (e.g. BRCA positive)</li> </ul>
LATER	<p>Ultrasound evaluation should be postponed for duration of pandemic</p> <p>Patients may still be referred for ultrasound assessment, but appointments will not be given until pandemic is over; appropriate systems should be put in place to ensure appointments take place at a later date</p>	<ul style="list-style-type: none"> <li>● Abnormal uterine bleeding, non-severe, in non-postmenopausal patients               <ul style="list-style-type: none"> <li>- Breakthrough bleeding while on hormonal medication</li> <li>- Heavy menstrual bleeding/menorrhagia without associated anemia</li> <li>- Infrequent menstrual bleeding (oligomenorrhea)</li> <li>- Intermenstrual/irregular bleeding</li> <li>- Perimenopausal abnormal uterine bleeding</li> </ul> </li> <li>● Non-acute pelvic pain               <ul style="list-style-type: none"> <li>- Chronic pelvic pain</li> <li>- Cyclical dyschezia</li> <li>- Dysmenorrhea</li> <li>- Dyspareunia</li> </ul> </li> <li>● Family history of gynecological malignancy (no genetic predisposition known/identified)</li> <li>● Incontinence</li> <li>● Infertility and recurrent pregnancy loss</li> <li>● Prolapse</li> <li>● Review of previously noted 'likely benign' adnexal pathology               <ul style="list-style-type: none"> <li>- Unilocular cyst</li> <li>- Endometrioma</li> <li>- Dermoid/mature cystic teratoma</li> <li>- Hemorrhagic ovarian cyst (including corpus luteal cyst)</li> <li>- Hydrosalpinx</li> <li>- Low risk of malignancy as per IOTA-ADNEX model (<math>&lt; 10\%</math>)</li> </ul> </li> <li>● Review of previously noted pelvic pathology               <ul style="list-style-type: none"> <li>- Uterine polyp(s)</li> <li>- Leiomyoma(s)</li> <li>- Adenomyosis</li> <li>- Endometriosis</li> </ul> </li> <li>● Review of intrauterine contraceptive device</li> <li>● Postmanagement of gynecological malignancy without signs or symptoms of recurrence</li> </ul>

BRCA, breast cancer gene; IOTA-ADNEX, International Ovarian Tumor Analysis Assessment of Different NEoplasms in the adneXa.

conditions, patients and healthcare providers should consider delaying ultrasound evaluation until resolution of the COVID-19 pandemic. Acute episodes of pelvic pain in the presence of persistent non-acute pelvic pain should continue to be evaluated as outlined above.

#### Postoperative/procedure complications (NOW)

Although some centers have suspended elective gynecological surgery, most centers continue to perform urgent gynecological oncology procedures. In all centers,

emergency procedures (e.g. Cesarean section, ectopic pregnancy, ovarian torsion) will still need to be performed during the pandemic and postoperative complications (e.g. hemorrhage, abscess, collections, hydronephrosis) should be considered. If there is suspicion of a procedure-related complication (e.g. perforation) or the patient experiences an adverse event post-procedure, such as after placement of an intrauterine contraceptive device (IUCD) (e.g. severe pain, bleeding, infection), gynecological ultrasound should be offered immediately. Ultrasound assessment should also be offered after major oncological procedures, if required (see also 'gynecological malignancy' section below).

### Infertility

Many centers have suspended elective assisted reproductive technology (ART) procedures during the pandemic. Scientific societies are cautioning against undergoing ART at this time<sup>1,2</sup>. However, ART in the setting of fertility preservation due to malignancy is expected to continue.

- Ovarian hyperstimulation syndrome (**NOW**): whether in the setting of ongoing ART for typical infertility or ART for fertility preservation, ovarian hyperstimulation syndrome remains a serious and acute gynecological problem that warrants immediate ultrasound evaluation.
- Infertility and recurrent pregnancy loss (**LATER**): ultrasound evaluation for infertility and recurrent pregnancy loss should be postponed until physical distancing recommendations are lifted and fertility centers can resume offering patient care.

### Abnormal uterine bleeding

In general, abnormal uterine bleeding (AUB) in premenopausal patients represents a non-life-threatening benign condition. Ultrasound evaluation of the following forms of AUB can be postponed until a later date (once physical distancing recommendations are lifted). If patients are troubled by their symptoms during this time, they should consider arranging a telephone/video consultation with their family physician or gynecologist to help them manage their symptoms empirically.

- Breakthrough bleeding while taking hormonal medication (**LATER**).
- Heavy menstrual bleeding (HMB) without anemia (**LATER**).
- Infrequent menstrual bleeding (oligomenorrhea) or polycystic ovary syndrome (**LATER**). If possible, pregnancy should be ruled out.
- Intermenstrual bleeding (**LATER**).
- Perimenopausal AUB (**LATER**).

In the following cases, AUB may require more timely assessment:

- HMB with severe anemia or hemodynamic instability (**NOW**):

- a) Timely ultrasound evaluation will be required if empirical therapy is unsuccessful and the patient has sequelae due to the anemia. In these cases, the clinician should aim to better understand the etiology of HMB in order to optimize medical therapy. However, the majority of causes of HMB are benign and surgical intervention may not be available due to the need to redirect hospital resources. As such, healthcare providers should consider whether ultrasound evaluation may alter patient management during the pandemic.
- b) Patients with abnormal HMB will require urgent assessment, as some will be likely to have serious pathology, such as cervical malignancy.

- Postmenopausal bleeding (**SOON**):

- a) Endometrial cancer must be ruled out in patients with postmenopausal bleeding. Fortunately, amongst patients with postmenopausal bleeding, cancer is still relatively uncommon, and when present, it is not generally aggressive and fast-developing<sup>3</sup>. In normal circumstances, patients with postmenopausal bleeding are triaged for assessment within 2 weeks of presentation<sup>4</sup>. Considering the current COVID-19 pandemic, we propose delaying this assessment by 4 weeks (i.e. assessment at approximately 6 weeks is recommended).

- Postcoital bleeding (**SOON**):

- a) Speculum examination and/or cervical smear should be considered;
- b) The possibility of cervical cancer should be considered and necessary steps taken to ensure this is not missed.

### Abdominopelvic 'mass'

Abdominopelvic masses may be diagnosed incidentally during imaging for unrelated indication. Alternatively, patients may present to a healthcare provider with a self-diagnosed abdominopelvic mass. We propose triaging such patients based on the associated symptomatology.

- Abdominopelvic 'mass' with associated symptoms (**NOW** or **SOON**): depending on the severity of the presenting associated symptoms, the healthcare provider should consider referring the patient to the emergency department for urgent evaluation. This may be necessary if there is a concern for malignancy (signs of bowel obstruction, nausea or vomiting, anorexia, early satiety, unanticipated weight loss, increased abdominal girth). Although associated symptoms (mass effect leading to pressure, bladder/bowel symptoms) are not usually acute or life-threatening, they may signal advanced ovarian cancer, in which case, it may be reasonable to recommend that ultrasound assessment should be carried out by an expert soon and appropriate treatment commenced. A high risk of malignancy



would reasonably be defined as  $\geq 10\%$  as per the IOTA-ADNEX model<sup>5</sup>. The IOTA-ADNEX model can be used online free of charge (<https://www.iotagroup.org/research/iota-models-software/adnex-risk-model>).

- Abdominopelvic ‘mass’ without associated symptoms (SOON or LATER): the healthcare provider may consider delaying the ultrasound evaluation until the resolution of the pandemic if there is a known history of pelvic pathology, such as leiomyoma. Otherwise, a shorter delay of 4 weeks would be acceptable if this is a new incidental finding and the patient is asymptomatic.

### Gynecological malignancy (SOON)

During the COVID-19 pandemic, consider whether ultrasound imaging by an expert can be fully replaced by computed tomography (CT) or magnetic resonance imaging (MRI) for initial tumor staging, treatment effect evaluation or signs of recurrent disease. Otherwise, ultrasound scanning by an expert should be performed soon in the following situations:

- First diagnosis:
  - a) Characterization of abdominopelvic mass using ultrasound.
  - b) Ultrasound staging for biopsy-proven or incidentally diagnosed (during unrelated imaging) gynecological malignancy, if useful for management.
  - c) To rule out postoperative or procedure complications, such as collections, hydronephrosis, free fluid and pleural effusions that need drainage.
- Evaluation of treatment effect: although it is beneficial to use the same imaging method that was used at baseline for evaluation of tumor response, CT and/or MRI should be preferred over ultrasound.
- Recurrent disease: in women with signs of recurrent gynecological malignancy (e.g. elevation of tumor markers, new symptoms) in whom ultrasound findings may enable effective oncology treatment, ultrasound assessment should be performed promptly. Balancing the risks and benefits of ultrasound or other imaging methods is important in patients with typical signs of recurrence (e.g. ascites, dyspnea, early satiety) in whom palliative symptomatic care may be the only viable option for care.

### Review of previously noted pathology (LATER)

Many patients will have undergone a previous gynecological ultrasound scan that has called for reassessment, which may be due in the next few months. Below, we highlight a list of possible reasons for reassessment. In all of the following scenarios, we suggest delaying the follow-up ultrasound assessment until resolution of the pandemic. In case of an adnexal mass, the risk of malignancy and acute complication is low if benign morphology was noted previously<sup>6</sup>.

- Uterine:
  - a) Uterine polyp(s).
  - b) Leiomyoma(s).
  - c) Adenomyosis.
- Ovarian:
  - a) Unilocular cyst measuring  $< 10$  cm in its largest diameter.
  - b) Endometrioma.
  - c) Dermoid cyst (mature cystic teratoma).
  - d) Hemorrhagic cyst (including corpus luteal cyst).
  - e) Mass with low risk of malignancy as per the IOTA-ADNEX model ( $< 10\%$ )<sup>5</sup>.
- Extrauterine and extraovarian:
  - a) Endometriosis.
  - b) Hydrosalpinx.

### Review of intrauterine contraceptive device (LATER)

During the pandemic, there is expected to be a decrease in face-to-face consultations, which will likely mean a reduction in appointments for placement of IUCD. However, contraception is essential and patients should still be offered IUCD as an option. Should a patient choose an IUCD and undergo placement, we recommend postponing any routine evaluation of placement by gynecological ultrasound until the resolution of the pandemic. If IUCD strings cannot be seen on speculum examination, we suggest recommending to the patient back-up contraception and postponing ultrasound evaluation, as it is known that asymptomatic perforation or expulsion is very rare.

### Urogynecological complaints (LATER)

In the vast majority of cases, urogynecological complaints are not dangerous or life-threatening. Ultrasound evaluation should be delayed until the resolution of the pandemic for cases of:

- Incontinence.
- Prolapse.

### Follow-up of gynecological malignancy after completion of oncology treatment (LATER)

Patients undergoing active follow-up based on ultrasound should be counseled about the symptoms of recurrent disease and be advised to inform the gynecological oncology team in charge of their care by telephone if they develop any such symptoms.

## GENERAL GUIDANCE

### Screening for SARS-CoV-2

All women in need of care should be triaged based on their symptoms and infection status. Ideally, this should be carried out over the phone by a senior healthcare practitioner prior to an appointment. However, in the event that the

patient is first seen in the clinic, the healthcare professional undertaking triage should wear appropriate personal protective equipment (PPE). Triage for common symptoms, such as cough and fever<sup>7</sup>, is critical before a patient gains access to a clinical area for an ultrasound scan or consultation. Screening for travel, occupation, contact and cluster (TOCC) risk factors should also be implemented. If the local prevalence of COVID-19 increases, a policy of managing all patients as high risk may need to be implemented at some point. We also recommend that senior healthcare practitioners acquire and consider the details of the clinical history of the women to determine whether they need to attend the hospital or clinic.

### Policy for patients with probable or confirmed COVID-19

Any woman with probable or confirmed COVID-19 should be asked not to attend the unit. If assessment is required, they must be seen in a designated COVID-19 area. Only screen-negative patients or patients with probable COVID-19 who need to be reviewed without delay should be asked to attend the unit. If an ultrasound scan is required, we recommend that one ultrasound machine and room is designated for patients with probable or confirmed COVID-19, if possible. It is important to clean the equipment according to safety guidelines<sup>8</sup>.

### Patients with suspicion of COVID-19 requiring admission

If a patient with suspicion of COVID-19 is stable, they should be sent home to self-isolate for 7 days, if clinically appropriate. Ideally, any patient who is cohabiting with someone who shows possible symptoms of COVID-19 should self-isolate for 14 days; however, in the context of early-pregnancy care, this is unlikely to be practical<sup>9</sup>. Any rooms or areas in the department in which the patient was present will require deep cleaning. If the patient requires admission to the hospital, the location will depend on the reason for admission and availability of a side room until SARS-CoV-2 testing confirms their status.

Any patient with a suspicion of possible SARS-CoV-2 infection must be highlighted immediately to all healthcare team members.

## APPOINTMENT SUPPORT

### Precautions that should be taken in waiting areas and examination rooms

1. Considering the recommendation for social distancing, it is important to respect the time of scheduled visits, to space out the appointment intervals in order to prevent crowding in the waiting room and to space the seats in the waiting areas to at least 2 m apart.
2. Hand sanitizer should be made available at the entrance to and within the waiting rooms. Pregnant

patients and their partners (if present) should be advised to use it immediately upon arrival, at frequent intervals during their stay in the department and prior to the ultrasound scan. If hand sanitizer is not available due to shortage, then women should be advised to wash their hands with soap for a minimum of 20 s prior to the scan.

3. Facemasks must be made available and used according to previously published guidance<sup>10</sup>. Specifically, patients with symptoms or judged to have suspected or probable COVID-19 should wear a surgical mask. Sonographers should wear a surgical facemask or respirator (N95, FFP2, FFP3) depending on the risk profile of the patient.
4. Patients should be asked, when arranging their appointment, to either attend on their own or with only one other adult. No children or adult over the age of 60 years should attend the appointment. Women with symptoms suggestive of possible SARS-CoV-2 infection should avoid visiting the unit, unless there is a strong clinical indication for a visit. In such circumstances, the woman should be seen and assessed in a designated 'contaminated' area or SARS-CoV-2 assessment area.

### Guidance for staff undertaking routine or specialist ultrasound scans

1. Guidance on cleaning and disinfection of ultrasound transducers and equipment, and how to protect the patients and ultrasound providers during obstetric and gynecological scans, has been provided in a separate document<sup>8</sup>.
2. All recommendations from local infection-control departments should be followed, including:
  - The sonographer's arms should be bare below the elbows;
  - The sonographer should not wear a watch or any jewelry.
3. Practitioners should wash their hands or use hand sanitizer both before and after direct patient contact.
4. Practitioners should use latex-free disposable gloves during the ultrasound examination and change them after each patient.
5. We recommend the use of a three-ply surgical mask as a minimum when performing ultrasound scans, as sonographers spend a significant amount of time during an examination in close proximity to the patient. When managing patients with suspected/probable/confirmed COVID-19, an appropriate respirator should be used (N95, FFP2, FFP3)<sup>10</sup>.
6. The use of single-use gel packs is recommended, instead of gel containers, even for transabdominal scans.
7. Non-clinical staff (e.g. receptionists and clerks) are advised to follow local infection-control procedures. If they are able to perform their tasks without being in

close proximity to patients, use of a three-ply surgical mask should not be necessary.

- All personnel working in ultrasound units should be aware of the potential symptoms of SARS-CoV-2 infection, such as new onset of cough, fever and shortness of breath. If they develop any of these symptoms, they should immediately seek medical advice and arrange testing, if allowed by local protocols.

### Coordinating your local unit during COVID-19 pandemic

In addition to the usual day-to-day requirements for running your local unit, we recommend the following:

- All PPE<sup>10</sup> must be checked daily to ensure your unit is stocked and prepared.
- All staff must be fit tested for FFP3 masks and records must be kept.
- Managers should anticipate that staff (or members of their family) may become unwell during the pandemic, and therefore, careful planning of staff and contingency planning should be carried out in accordance with local availability.
- If patients are tested for SARS-CoV-2, ensure that records of the tests sent are kept and that these results are checked daily. Ensure that the patient is informed of the result, and if they were admitted, the ward staff and team in the hospital are also informed as soon as possible.
- If multidisciplinary team (MDT) meetings are relevant to practice, we highly encourage units to conduct weekly MDT meetings, which can be arranged using an online meeting platform (e.g. Zoom), to discuss cases.
- Considering that there is a high risk of SARS-CoV-2 transmission between staff, social distancing with colleagues should be observed where possible and meetings should be kept to the minimum necessary. Meal breaks should be taken in isolation and not as a group.

### AUTHORS

**T. Bourne**, Early Pregnancy and Acute Gynaecology Unit, Department of Obstetrics and Gynaecology, Queen Charlotte's and Chelsea Hospital, Imperial College London, London, UK; Department of Obstetrics and Gynaecology, University Hospitals Leuven, Leuven, Belgium; KU Leuven, Department of Development and Regeneration, Leuven, Belgium

**M. Leonardi**, Acute Gynecology, Early Pregnancy & Advanced Endoscopic Surgery Unit, Sydney Medical School Nepean, University of Sydney Nepean Hospital, Penrith, Sydney, Australia

**C. Kyriacou**, Early Pregnancy and Acute Gynaecology Unit, Department of Obstetrics and Gynaecology, Queen

Charlotte's and Chelsea Hospital, Imperial College London, London, UK

**M. Al-Memar**, Early Pregnancy and Acute Gynaecology Unit, Department of Obstetrics and Gynaecology, Queen Charlotte's and Chelsea Hospital, Imperial College London, London, UK

**C. Landolfo**, Fondazione Policlinico Universitario Agostino Gemelli, IRCCS, Dipartimento Scienze della Salute della Donna, del Bambino e di Sanità Pubblica, Rome, Italy

**D. Cibula**, Gynaecological Oncology Centre, Department of Obstetrics and Gynaecology, First Faculty of Medicine, Charles University and General University Hospital in Prague, Prague, Czech Republic

**G. Condous**, Acute Gynecology, Early Pregnancy & Advanced Endoscopic Surgery Unit, Sydney Medical School Nepean, University of Sydney Nepean Hospital, Penrith, Sydney, Australia

**U. Metzger**, Centre d'Échographie de l'Odéon, Paris, France

**D. Fischerova**, Gynaecological Oncology Centre, Department of Obstetrics and Gynaecology, First Faculty of Medicine, Charles University and General University Hospital in Prague, Prague, Czech Republic

**D. Timmerman**, Department of Obstetrics and Gynaecology, University Hospitals Leuven, Leuven, Belgium; KU Leuven, Department of Development and Regeneration, Leuven, Belgium

**T. van den Bosch**, Department of Obstetrics and Gynaecology, University Hospitals Leuven, Leuven, Belgium

### ACKNOWLEDGMENT

Peer review was provided by Juan-Luis Alcazar (Department of Obstetrics and Gynecology, Clinica Universidad de Navarra, Pamplona, Spain), Misty Blanchette-Porter (Larner College of Medicine at the University of Vermont Obstetrics, Gynecology, and Reproductive Sciences Division, Reproductive Medicine and Infertility Burlington, VT, USA), Christina Fotopoulou (Department of Surgery and Cancer, Imperial College London, London, UK) and Wouter Froyman (KU Leuven, Department of Development and Regeneration, Leuven, Belgium).

### REFERENCES

- American Society for Reproductive Medicine. COVID-19: Suggestions On Managing Patients Who Are Undergoing Infertility Therapy Or Desiring Pregnancy. 2020. <https://www.asrm.org/news-and-publications/news-and-research/press-releases-and-bulletins/covid-19-suggestions-on-managing-patients-who-are-undergoing-infertility-therapy-or-desiring-pregnancy/>. [Accessed March 24, 2020]
- European Society of Human Reproduction and Embryology. Coronavirus Covid-19: ESHRE statement on pregnancy and conception. 2020. <https://www.eshre.eu/Press-Room/ESHRE-News>. [Accessed March 24, 2020]
- The American College of Obstetricians and Gynecologists. The Role of Transvaginal Ultrasonography in Evaluating the Endometrium of Women With Postmenopausal Bleeding. *Obstet Gynecol* 2018; 131: e124–129.
- Morrison J, Gillespie S, MacKenzie IZ. "Two week wait" standards for suspected gynaecological malignancy. On target, but missing the point? *J Br Menopause Soc* 2003; 9: 170–172.
- Van Calster B, Van Hoorde K, Valentin L, Testa AC, Fischerova D, Van Holsbeke C, Savelli L, Franchi D, Epstein E, Kaijser J, Van Belle V, Czekierdowski A, Guerriero S, Fruscio R, Lanzani C, Scala F, Bourne T, Timmerman D. Evaluating the risk of ovarian cancer before surgery using the ADNEX model to differentiate between

- benign, borderline, early and advanced stage invasive, and secondary metastatic tumours: prospective multicentre diagnostic study. *BMJ* 2014; **349**: g5920.
6. Froyman W, Landolfo C, De Cock B, Wynants L, Sladkevicius P, Testa AC, Van Holsbeke C, Domali E, Fruscio R, Epstein E, dos Santos Bernardo MJ, Franchi D, Kudla MJ, Chiappa V, Alcazar JL, Leone FPG, Buonomo F, Hochberg L, Coccia ME, Guerriero S, Deo N, Jokubkiene L, Kaijser J, Coosemans A, Vergote I, Verbakel JY, Bourne T, Van Calster B, Valentin L, Timmerman D. Risk of complications in patients with conservatively managed ovarian tumours (IOTA5): a 2-year interim analysis of a multicentre, prospective, cohort study. *Lancet Oncol* 2019; **20**: 448–458.
  7. Guan WJ, Ni ZY, Hu Y, Liang W, Ou C, He J, Liu L, Shan H, Li C, Hui D, Du B, Li L. Clinical Characteristics of Coronavirus Disease 2019 in China. *N Engl J Med* 2020. DOI: 10.1056/NEJMoa2002032.
  8. Poon LC, Abramowicz JS, Dall'Asta A, Sande R, ter Haar G, Marsal K, Brezinka C, Miloro P, Basseal J, Westerway SC, Abu-Rustum RS. ISUOG Safety Committee Position Statement on safe performance of obstetric and gynecological scans and equipment cleaning in context of COVID-19. *Ultrasound Obstet Gynecol* 2020; **55**: 709–712.
  9. Bourne T, Kyriacou C, Coomarasamy A, Al-Memar M, Leonardi M, Kirk E, Landolfo C, Blanchette-Porter M, Small R, Condous G, Timmerman D. ISUOG Consensus Statement on rationalization of early-pregnancy care and provision of ultrasonography in context of SARS-CoV-2. *Ultrasound Obstet Gynecol* 2020; **55**: 871–878.
  10. Abramowicz JS, Basseal JM, Brezinka C, Dall'Asta A, Deng J, Harrison G, Marsal K, Lee JCS, Lim A, Miloro P, Poon LC, Salvesen KJ, Sande R, ter Haar G, Westerway SC, Xie MX, Lees C. ISUOG Safety Committee Position Statement on use of personal protective equipment and hazard mitigation in relation to SARS-CoV-2 for practitioners undertaking obstetric and gynecological ultrasound. *Ultrasound Obstet Gynecol* 2020; **55**: 886–891.